Review Article

DOI: https://dx.doi.org/10.18203/issn.2455-4529.IntJResDermatol20210589

Literature review: manifestation of skin lesion on COVID-19

Yohanes Firmansyah^{1*}, Sukmawati Tansil Tan², Jessica Elizabeth¹, Christopher Lauren¹

Received: 10 December 2020 Revised: 14 January 2021 Accepted: 15 January 2021

*Correspondence:

Dr. Yohanes Firmansyah,

E-mail: yohanesfirmansyah28@gmail.com

Copyright: © the author(s), publisher and licensee Medip Academy. This is an open-access article distributed under the terms of the Creative Commons Attribution Non-Commercial License, which permits unrestricted non-commercial use, distribution, and reproduction in any medium, provided the original work is properly cited.

ABSTRACT

New cases of pneumonia, which spread rapidly and are deadly, have spread throughout the world. This disease is known as severe acute respiratory syndrome coronavirus 2 (SARS-CoV-2) or corona virus disease 2019 (COVID-19) with a viral etiology in the form of novel coronavirus 2019 (2019-nCoV). This disease has extensive clinical manifestations starting from the lungs, hematology system, heart, nerves, reproduction, and the skin. The thing to be aware of is that the skin manifestations in the form of atypical lesions are often found in COVID-19. Common skin manifestations on COVID-19 are erythema-edema with vesicles or pustules (pseudo-chilblain), vesicular eruption, maculopapular rash, urticaria, and livedo lesion. This literature review discusses comprehensively what kind of skin lesions can be suspected of being part of a COVID-19 infection. This literature review is useful for increasing the awareness of doctors about COVID-19 infection and may help in early diagnose of COVID-19 infection and prevent further transmission.

Keywords: Skin manifestation, COVID-19, SARS-CoV-2

INTRODUCTION

A new and unexplained pneumonia case started in Wuhan city, China in December 2019. Experts and the government are taking immediate steps to determine the etiology to prevent the epidemic. The world health organization (WHO) gave the new virus terminology as novel coronavirus 2019 (2019-nCoV) on January 12, 2020 and gave the disease caused by 2019-nCov as corona virus disease 2019 (COVID-19) and coronavirus study group (CSG) from the international committee on virus taxonomy called 2019-nCoV a severe acute respiratory syndrome coronavirus 2 (SARS-CoV-2) and became a global epidemic as a marker of a very serious problem on January 20, 2020.1-3 The confirmed case of infection from SARS-COV2 on August 20, 2020 has infected 22,213,869 cases worldwide with a total death of 781,677 people. The country with the highest SARS-CoV infection is the United States with 11,887,224 cases,

Europe 3,841,452 cases, Southeast Asia 3,308,987 cases, Eastern Mediterranean with 1,776,889 cases, and Africa with 966,352 cases.⁴ Indonesia as part of a Southeast Asian country reported 147,211 confirmed cases, 40,119 in treatment, 100,674 recovered and 6,418 deaths (case fatality rate: 4.4%) on 20 August 2020.^{5,6}

The clinical manifestations of COVID-19 infection are very unclear and resemble many other diseases. Reports from around the world have revealed that the spectrum of this disease is not only centered on the lungs but can extend to various organs to multiple organs with clinical symptoms from mild to severe and lead to death. Reports from various studies state that Covid-19 can attack the nervous system, gastrointestinal-hepatobiliary system, urological system, cardiovascular and metabolic systems, hematology system, reproductive system especially in pregnancy, integumentary or mucocutaneous system with

¹Faculty of Medicine, Tarumanagara University, Banten, Indonesia

²Department of Dermatology and Venereology, Faculty of Medicine, Tarumanagara University, Banten, Indonesia

a form of efflorescence that is actually typical for other diseases, such as varicella.⁷⁻²⁸

The most common symptoms form COVID-19 are fever, myalgia, cough, fatigue, pneumonia, and respiratory problems. Rare disorders include headache, hemoptysis, diarrhea and coughing up blood.²⁹⁻³¹

EPIDEMIOLOGY AND ONSET

In mid-August 2020 cases of COVID-19 were found that hit all countries, even though several countries had started declaring countries free of new COVID-19 cases but in fact, COVID-19 infection had to be watched out for because the transmission method was easy and had very clinical symptoms. diverse. One of the clinical symptoms that appear is skin manifestation. Symptoms or skin lesions do not always appear in all patients with confirmed COVID-19. Recalcati described that only 20.45% of COVID-19 patients treated at the Lecco hospital (Lombardy region, Italy) manifested in the form of an erythematous rash (n=14), extensive urticaria (n=3) or varicella-like vesicles (n=1).32 Firmansyah, Elizabeth colleagues' study that reviewed and manifestations in key populations found that only 42.86% of patients presented with skin lesions.³⁰

Regarding the onset of skin manifestations presented in the literature in a very varied range. Research by Zhao et al reviewed skin lesions appearing 9.92 (1-30) days after the appearance of systemic symptoms such as fever, cough, diarrhea, weakness, fatigue, lethargy, and difficulty breathing.²⁹ Research by Firmansyah, Elizabeth, and colleagues revealed that maculopapular skin manifestations appeared 10.7 (7-13) days after the appearance of clinical symptoms of COVID-19.³⁰ Other studies have also revealed that skin manifestations can appear more than 30 days after the first onset of symptoms of COVID-19.³⁵

PATHOGENESIS

The new study concluded ACE-2 as a functional host receptor for infection from SARS-CoV-2. The expression of the ACE-2 receptor with its binding affinity for the SARS-Cov 2 virus was 10 to 20 times higher. It is on the basis of this receptor expression that clinical manifestations, replication, severity, and transmission of the SARS-Cov 2 virus are explained at the level of molecular biology. Research using animal or mouse studies found that the expression of ACE-2 plays an important role in the incidence of vascular disorders, lung pathology, severity of infection, and the occurrence of respiratory acidosis mechanisms that trigger respiratory failure.³⁶ Physiologically, the ACE-2 receptor is spread in various body tissues, one of which is excreted in keratinocyte tissue and epidermal basal cells.37,38 Recent research has shown that the expression of ACE-2 extends to the basal cell layer of hair follicles, sebaceous gland cells and smooth muscle cells surrounding the sebaceous

glands, and eccrine cells.³⁹ These results were further confirmed by IHC, which showed ACE2 positive keratinocytes in the basal stratum, spinosum stratum, and epidermal granulosum stratum.⁴⁰ In addition, Li et al. found that CD8 and T cells had a significant positive correlation with ACE2 expression in the skin.⁴¹ On the basis of the pathophysiology and pathogenesis of SARS-Cov 2 virus infection and its relationship with the ACE-2 receptor which is not only spread in the lungs but throughout the skin layer, it is not surprising if the manifestation of skin lesions also appears as a result of the similarity of the ACE-2 receptor on both types of organs

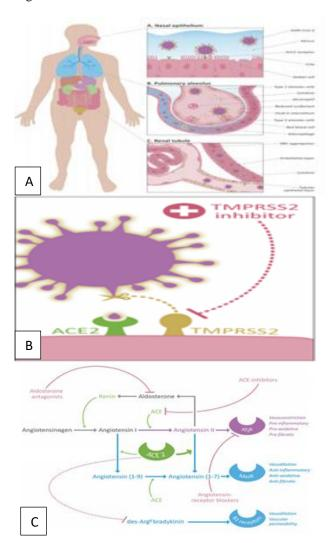

Figure 1 (A-C): Distribution and pathogenesis of ACE-2.³⁰

CLASSIFICATION

The various efflorescence of the skin manifestations caused by COVID-19 make it difficult to classify COVID-19 because of its manifestations that resemble other diseases. Joob et al reported a petechial rash in a COVID-19 patient from Thailand.⁴² The Italian study reported on varicella-like lesions, Fernandez (Spain)

reported the appearance of urticaria rash (urticarifrom rash) after 6 days of symptom onset.³⁷ Zhang (China) reported urticaria lesions.³⁸ Estebanez (Spain) reported a pruritic lesion of the heel, Henry (France) reported urticarial lesions and disseminated erythematous plaques eruption.³⁹⁻⁴³ Sachdeva (Italy) reported maculo-papular

lesions, morbilliform spots and hemorrhagic macular patches.²⁰ Mazzota (Italy) reported round red-purple lesions measuring 5-15 mm with indistinct margins on the soles of the feet.⁴⁰ Alramthan (Qatar) reported bilateral ischemic lesions on the acral with purplish red color on the dorsal part of the fingers.⁴¹

Table 1: Comparison of skin lesions from different case reports.

Author	Country	Efflorescence	Author's Comments Regarding Clinical Associations
Alramthan 2020 ⁴¹	Qatar	Reported 2 cases of 2 ischemic lesions and papules on the acral area with redpurplish color.	Ischemic lesions have the most common distribution appearing in the distal limbs, especially the lower limbs.
Firmansyah, et al ³⁰	Indonesia	Reported 3 cases with the maculopapular lesions with and without the itching which generally focused on lower limb area.	It is a key population group, namely health workers with an age range of 22-25 years.
Estébanez 2020 ³⁹	Spain	Reported 1 case of urticaria with itching (Confluent-erythematous-yellowish papules).	The patient is 28 years old (Female). The skin lesions appeared on the thirteenth day with persistent lesions and continued to evolve into thickened erythematous plaques and severe itching.
Fernandez 2020 ³⁷	Madrid, Spain	Reported 1 case of urticaria.	The patient was 32 years old (female) who appeared on the sixth day of symptoms. Treatment therapy using hydroxychloroquine and azithromycin.
Gianotti, 2020 ⁴²	Milan, Italy	5 cases with varying efflorescence in the form of exanthema on the trunk and legs, papular erthematous exanthema on the trunk, and undefined maculopapular eruption in 3 cases on the trunk, and maculo-papular purpura.	Male sex with papular erythematosus exanthema.
Henry 2020 ⁴³	Orléans, France	Reported 1 case with disseminated erythematous plaques eruption and urticaria lesions on face, hands and feet.	Generally, these lesions focus on the limb area, with pruritic lesions (similar to neurodermatitis).
Hunt 2020 ⁴⁴	New York, USA	Reported 1 case with varying efflorescence starting from indefinitely demarcated, morbilliform, maculopapular lesions, and patches without itching spread over the trunk and extremities and even the face area.	Variety of efflorescence over large areas may be due to prolonged fever.
Jimenez 2020 ⁴⁵	Madrid, Spain	Reported a case of purpura- erythematosus measuring millimeters in the peri-axillary flexural region.	The possibility of these lesions arising from old age (84 years) with treatment therapy in the form of hydroxychloroquine and lopinavir/ritonavir.
Joob 2020 ³⁶	Thailand	Reported skin patches with petechia.	No further data regarding follow-up symptoms.
Kolivras 2020 ⁵⁷	Brussels, Belgium	Reported 1 case with plaque lesion with infiltration and redness on the dorsal and lateral part of the foot.	Symptoms appear after 3 days of respiratory manifestations. This lesion is the only lesion with subjective pain.
Mahé 2020 ⁴⁷	Colmar, France	Reported 1 case of erythematous spots in the antecubital fossa area that spread to the trunk and armpit folds	The patient was 64 years old (female) who appeared 4 days after fever and disappeared on the ninth day.
Manalo 2020 ⁴⁸	Atlanta, Georgia	Reported 2 cases of unilateral livedoid patch resembling livedo reticularis without itching in the anterior thigh area and 1 case of asymptomatic patches such as livedo reticularis.	There was no association between age and gender because the respondents aged 67 (male) and 47 (female) generally appeared 7-10 days after the onset of symptoms.

Continued.

Author	Country	Efflorescence	Author's Comments Regarding Clinical Associations
Marzano 2020 ²³	Italy	Reported 22 cases with Varicella-like papulovesicular exanthem skin lesions on the limbs and trunk.	The age distribution is quite wide with a mean age of 60 years with 73% of respondents being male. Symptoms appear on days 2-12 and disappear after 4-15 days of treatment.
Mazzotta 2020 ⁴⁰	Italy	Reported 1 case of red-purplish patches with a circular shape measuring 9-15 mm and indistinct borders, focusing on the extremities.	This case occurs in children. Such lesions are generally in the lower leg area with additional manifestations of irritating itching
Najarian 2020 ⁴⁹	New Jersey, USA	Reported 1 case of morbilliform skin lesions in all four extremities and the entire trunk.	These numerous and extensive lesions appeared 1 day after the onset of respiratory symptoms. Case treated with azithromycin and benzonatate.
Recalcati, 2020 ²⁷	Recalcati	Reported 18 cases with 14 cases of erythematous patches, 3 cases of urticaria that spread over the trunk, and 1 case of chickenpox-like vesicles.	There was no association between the type of skin lesion and the severity of the disease, generally symptoms appeared on days 8-10 of illness or after hospital admission.
Sachdeva et al 2020 ²⁰	Milan, Italy	Reported 3 cases with maculopapular skin lesions with 1 case of Maculopapular itchy rash resembling Grover disease, 1 case of Diffuse maculopapular exanthem (morbilliform), macular hemorrhagic rash, and 1 case of Papular-vesicular, pruritic eruption.	Generally, patients are elderly group> 70 years.
Zhang 2020 ⁵⁰	Wuhan, China	Reported 7 cases that were quite unique in the form of ischemia in the acral area with accompanying symptoms such as cyanosis of the toes, bullae, and dry gangrene.	All of these cases focused on the leg area with symptom onset on day 19 (11-23) day. The possibility of such efflorescence arises due to COVID-19 therapy using low molecular weight heparin Treatment

There is a study that categorizes these skin manifestations very well, namely the study of Casas and colleagues who classified these skin manifestations into 5 main classifications based on three hundred seventy-five cases of patients infected with COVID-19 in Spain. The classification includes:⁵²

Erythema-edema with vesicles or pustules (pseudochilblain) in the leg area is found in 19% of cases in Spain. Some additional manifestations of this classification are the possible presence of cold acral, and there is purpura which focuses on the area of the extremities (hands and feet) which are generally asymmetric.

Vesicular eruptions that generally appear in the trunk area are monomorphic to poliform and contain hemorrhagic content in these vesicles which, if not managed properly, will become larger and spread rapidly to other areas of the body.

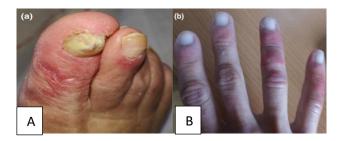

Figure 2: Eflorescence erythema-edema with vesicles and pustules (pseudo-chilblain) in the acral area.⁵²

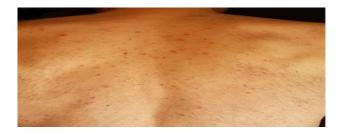

Figure 3: Distribution of monomorphic vesicles in the trunk area of a person with COVID-19 is confirmed.⁵²

Urticaria lesions mostly spread over trunk to extremities. It was found in 19% of cases of skin manifestations.

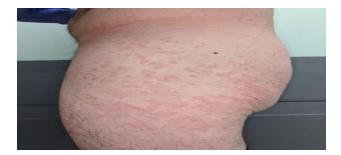

Figure 4: Urticaria lesions in lower extremity of COVID-19 confirmed.⁵²

Maculopapular rash of various sizes and numbers (Figure 5 A). Several case reports reveal a similar distribution picture of pityriasis rosea. A review of other cases also revealed infiltrated papules in the extremities (dorsum of the hands), pseudo vesicles (Figure 5 B) and erythema multiform is (Figure 5 C).

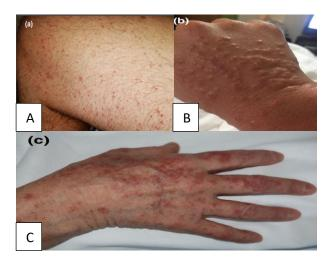

Figure 5: Erythema multiforme in the acral area of a confirmed COVID-19 patient.⁵²

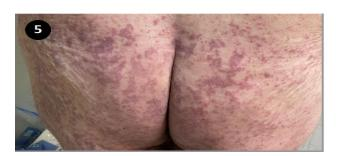

Figure 6: Livedo or necrosis arising as a manifestation of occlusive vascular.⁵²

Livedo or necrosis that arises as a manifestation of vascular occlusive and is spread over the trunk and acral areas. This type of lesion was reported to occur in 6% of

cases of patients with confirmed COVID-19 manifestations (Figure 6).

PREDISPOSITION FACTORS WITH SKIN MANIFESTATIONS ON COVID-19 INFECTION

There are still few studies that describe predisposing factors for the appearance of skin manifestations in COVID-19. Several studies have attempted to reveal the factors predisposing to the appearance of skin lesions in COVID-19, although they have not yet reached an advanced stage of research but can be considered as a factor predicting the appearance of skin lesions in COVID-19.

Age and gender

The distribution of data on age and sex in people with COVID-19 with skin manifestations is very broad. The distribution of age data in Zhao and colleagues' study revealed a very large age range starting from 5 years old to 91 years old with a mean age of 49.03 years. Research in China is also in line with Zhao's research, with the average age of people with COVID -19 and skin manifestations of 45.55 years. The distribution of sex also cannot be used as a benchmark for the appearance of skin manifestations, but from some epidemiological data it is found that men are more likely to develop skin manifestations when compared to women (53 to 65%).³⁴

An interesting thing about the relationship between age and skin manifestations was shown by the research of Nieto and colleagues which revealed a tendency for younger ages (children) with a mean age of 12 years (1-29 years) to have a tendency for skin lesions in the form of erythema multiforme while at age the older adults with a mean age of 23.4 (2-56) years were dominated by erythema-edema efflorescence with vesicles and pustules (pseudo-chilblain). The age difference between these two groups was statistically significant (p<0.05). ⁵²

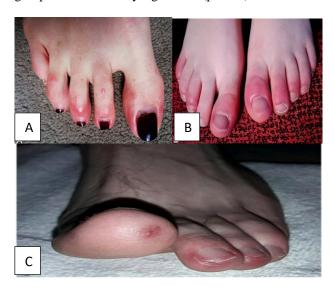

Figure 7: Efflorescence erythema-edema with vesicles and pustules in the acral region.⁵³

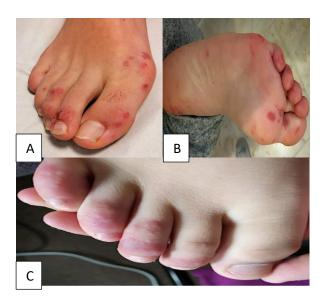

Figure 8: Efflorescence of erythema multiforme in the acral area.⁵³

Comorbidity and history of previous disease

A literature that discusses the relationship between comorbidity and previous disease history is presented by Galvan and colleagues who in their paper found no difference between smoking, hypertension and diabetes on the appearance of skin manifestations in COVID-19 sufferers. The search from various sources revealed 44 of the 375 patients smoked. 10 out of 18 patients had hypertension, and 6 of 18 patients had a history of diabetes mellitus.⁵³ This variable was chosen because the hypothesis in the form of skin manifestations emerged as a result of low body immunity.

Immunity reaction and laboratory parameters

Deductively, lower immunity will cause more severe clinical manifestations than population groups with a better immune system. Research from Zhao and colleagues revealed that the group with skin COVID-19 manifestations of infection found lymphocytopenia in 76.92% of cases, an increase in CRP in 33.33% of cases, an increase in LDH in 46.17% of cases.34 On the other hand, Zhang et al also revealed thrombocytopenia as an important factor in the occurrence of petechias in confirmed cases of COVID-19 infection. 50-51

Research from Firmansyah and colleagues also revealed a possible correlation between laboratory profiles and the incidence of COVID-19 skin manifestations in key population groups, namely health workers of the same age, found the fact that levels of hemoglobin, hematocrit, platelets, erythrocytes, leukocytes, and neutrophils-lymphocyte Ratio (NLR) was lower in COVID-19 cases with skin manifestations.³⁰

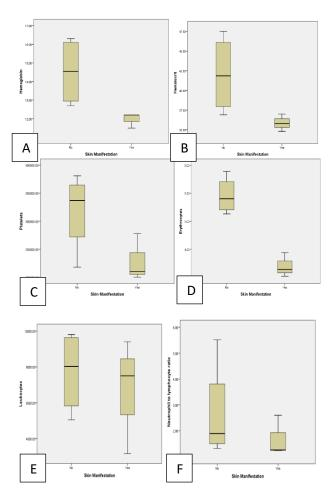

Figure 9: Parameter comparison of laboratory profiles in respondents with confirmed COVID-19 with or without skin manifestations.

Infection severity

The severity of infection as a predictor of the incidence of skin manifestations of COVID-19 was described by Zhang et al who reported 7 cases of COVID-19 infection with critical clinical symptoms and physical parameters that found limb ischemia with various symptoms followed by other manifestations of cyanosis, purpura, and dry gangrene. This may be caused by multiple organ damage due to immune system reactions and vascular disorders. ³⁴

Research from Recalcti et al explained that skin manifestations due to COVID-19 are a common manifestation like other viral infections and there is no related relationship between pneumonia due to COVID-19.³² Contradictory to the literacy of Galvan et al revealed that the increasing severity of pneumonia will increase the likelihood of skin manifestations ranging from vascular lesions, urticaria lesions, maculopapular lesions, pseudo-chilblain lesions, to necrotic lesions.⁵³

PROGNOSIS AND MANAGEMENT

Until mid-August 2020 (August 16th 2020), confirmed cases had reached 21,462,593 incidents with a cure rate

of 13,448,779 events and a case fatality rate of 3.59%.⁴ Indonesia has recorded a number of confirmed cases of 137,468 cases with a case fatality rate of 4.4%.^{5,6} The overall prognosis of the incidence of COVID-19 is dubia and bonam. Some cases of death occur because of comorbid factors, with causes of death in the form of respiratory failure, hypoxemia, and respiratory acidosis. Management of the manifestations of skin lesions in COVID-19 is still supportive, such as treatment with antihistamine drugs, topical steroids and other symptomatic drugs. Special management of COVID-19 infection includes administration of hydroxychloroquine, vitamin C, azithromycin, levofloxacin, and others.⁵³

CONCLUSION

COVID-19 infection has various target organs, one of which is the skin. The skin manifestations of COVID-19 infection can resemble other diseases, are not specific and do not necessarily appear in all patients, but can help make the diagnosis. Some of the clinical features that have been reported are erythema-edema with vesicles or pustules (pseudo-chilblain), vesicular eruption, maculopapular rash, urticaria, and livedo lesion. Cutaneous manifestations usually appear at the end of the acute phase, following the respiratory symptoms. Age, sex, and lower immunity are thought to be predisposing factors for skin manifestations. Management of skin manifestations to date has been in the form of conservative medical therapy.

Recommendations

Clinicians should consider cutaneous manifestations as a characteristic feature of COVID-19 infection so that the diagnosis can be made earlier and exclude the differential diagnosis. The most important thing to do in clinical practice is to always keep the hygiene and protect yourself with personal protective equipment. A decrease in awareness of various diseases is a very fatal thing.

Funding: No funding sources Conflict of interest: None declared Ethical approval: Not required

REFERENCES

- 1. AHC Media. Beating the Pandemic: What Emergency Providers Should Know About COVID-19. Pediatr Emerg Med Reports. 2020.
- 2. Du B, Qiu HB, Zhan X, Wang YS, Kang HYJ, Li XY et al. Pharmacotherapeutics for the new coronavirus pneumonia. Zhonghua Jie He Hu Xi Za Zhi. 2020;43(3):173-6.
- 3. Gorbalenya AE, Baker SC, Baric RS, Groot RJ De, Gulyaeva AA, Haagmans BL et al. The species and its viruses-a statement of the Coronavirus Study Group. Biorxiv (Cold Spring Harb Lab. 2020.
- 4. World Health Organization. WHO Coronavirus Disease (COVID-19) Dashboard. World Health

- Organization. 2020.
- Kemenkes RI. Situasi COVID-19. Kementrian Kesehatan Republik Indonesia. 2020.
- Asadi-Pooya AA, Simani L. Central nervous system manifestations of COVID-19: A systematic review. J Neurol Sci. 2020;413:116832.
- 7. Zhou Y, Li W, Wang D, Mao L, Jin H, Li Y et al. Clinical time course of COVID-19, its neurological manifestation and some thoughts on its management. Stroke Vasc Neurol. 2020;svn-2020-000398.
- 8. Kotfis K, Williams Roberson S, Wilson JE, Dabrowski W, Pun BT, Ely EW. COVID-19: ICU delirium management during SARS-CoV-2 pandemic. Crit Care. 2020;24(1):176.
- 9. Tian Y, Rong L, Nian W, He Y. Review article: gastrointestinal features in COVID-19 and the possibility of faecal transmission. Aliment Pharmacol Ther. 2020;51(9):843-51.
- 10. Cheong J, Bartell N, Peeraphatdit T, Mosli M, Al-Judaibi B. Gastrointestinal and liver manifestations of COVID-19. Saudi J Gastroenterol. 2020;26(5):226-32.
- 11. Sinonquel P, Roelandt P, Demedts I, Van Gerven L, Vandenbriele C, Wilmer A et al. COVID-19 and gastrointestinal endoscopy: what should be taken into account? Dig Endosc. 2020;32(5):723-31.
- 12. Agarwal A, Chen A, Ravindran N, To C, Thuluvath PJ. Gastrointestinal and Liver Manifestations of COVID-19. J Clin Exp Hepatol. 2020;10(3):263-5.
- 13. Musa S. Hepatic and gastrointestinal involvement in coronavirus disease 2019 (COVID-19): What do we know till now? Arab J Gastroenterol. 2020;21(1):3-8.
- 14. Wong SH, Lui RN, Sung JJ. Covid-19 and the digestive system. J Gastroenterol Hepatol. 2020;35(5):744-8.
- 15. Puliatti S, Eissa A, Eissa R, Amato M, Mazzone E, Dell'Oglio P et al. COVID-19 and urology: a comprehensive review of the literature. BJU Int. 2020;125(6):E7-14.
- 16. Kang Y, Chen T, Mui D, Ferrari V, Jagasia D, Scherrer-Crosbie M et al. Cardiovascular manifestations and treatment considerations in covid-19. Heart. 2020;heartjnl-317056.
- 17. Li B, Yang J, Zhao F, Zhi L, Wang X, Liu L et al. Prevalence and impact of cardiovascular metabolic diseases on COVID-19 in China. Clin Res Cardiol. 2020;109(5):531-8.
- 18. Bansal M. Cardiovascular disease and COVID-19. Diabetes Metab Syndr Clin Res Rev. 2020;14(3):247-50.
- 19. Yang Z, Wang M, Zhu Z, Liu Y. Coronavirus disease 2019 (COVID-19) and pregnancy: a systematic review. J Matern Neonatal Med. 2020;1-4.
- Sachdeva M, Gianotti R, Shah M, Lucia B, Tosi D, Veraldi S et al. Cutaneous manifestations of COVID-19: Report of three cases and a review of literature. J Dermatol Sci. 2020;98(2):75-81.
- 21. Wollina U, Karadağ AS, Rowland-Payne C, Chiriac A, Lotti T. Cutaneous Signs in COVID-19 Patients:

- A Review. Dermatol Ther. 2020;dth.13549.
- 22. Ortega-Quijano D, Jimenez-Cauhe J, Burgos-Blasco P, Jimenez-Gomez N, Fernandez-Nieto D. Reply to "Varicella-like exanthem as a specific COVID-19—associated skin manifestation: multicenter case series of 22 patients": Discussing specificity. J Am Acad Dermatol. 2020;83(1):e87.
- 23. Marzano AV, Genovese G, Fabbrocini G, Pigatto P, Monfrecola G, Piraccini BM et al. Varicella-like exanthem as a specific COVID-19–associated skin manifestation: Multicenter case series of 22 patients. J Am Acad Dermatol. 2020;83(1):280-5.
- 24. Huang C, Wang Y, Li X, Ren L, Zhao J, Hu Y et al. Clinical features of patients infected with 2019 novel coronavirus in Wuhan, China. Lancet. 2020;395(10223):P497-506.
- 25. Zhu N, Zhang D, Wang W, Li X, Yang B, Song J et al. A novel coronavirus from patients with pneumonia in China, 2019. N Engl J Med. 2020;382(8):727-33.
- 26. Adhikari SP, Meng S, Wu YJ, Mao YP, Ye RX, Wang QZ, et al. Epidemiology, causes, clinical manifestation and diagnosis, prevention and control of coronavirus disease (COVID-19) during the early outbreak period: A scoping review. Infectious Diseases of Poverty. 2020;9(1):29.
- 27. Recalcati S. Cutaneous manifestations in COVID-19: a first perspective. J Eur Acad Dermatology Venereol. 2020;26.
- 28. Zhao Q, Fang X, Pang Z, Zhang B, Liu H, Zhang F. COVID-19 and cutaneous manifestations: A systematic review. J Eur Acad Dermatology Venereol. 2020;34(11):2505-10.
- 29. Firmansyah Y, Elizabeth J, Tan ST. Skin manifestation in COVID-19 infection: a thousand appearances (immune response perspective). Int J Res Dermatology. 2020;6(6):776.
- 30. Bourgonje AR, Abdulle AE, Timens W, Hillebrands J, Navis GJ, Gordijn SJ et al. Angiotensin-converting enzyme 2, SARS-CoV-2 and the pathophysiology of coronavirus disease 2019 (COVID-19). J Pathol. 2020;251(3):228-48.
- 31. Liao X, Xiao J, Li SH, Xiao LL, Cheng B, Fu XB, et al. Critical role of the endogenous renin-angiotensin system in maintaining self-renewal and regeneration potential of epidermal stem cells. Biochim Biophys Acta Mol Basis Dis. 2019;1865(10):2647-56.
- 32. Harmer D, Gilbert M, Borman R, Clark KL. Quantitative mRNA expression profiling of ACE 2, a novel homologue of angiotensin converting enzyme. FEBS Lett. 2002;532(1-2):107-10.
- 33. Grzegrzolka J, Swiatko K, Pula B, Zamirska A, Olbromski M, Bieniek A, et al. ACE and ACE2 expression in normal and malignant skin lesions. Folia Histochem Cytobiol. 2013;51(3):232-8.
- 34. Xue X, Mi Z, Wang Z, Pang Z, Liu H, Zhang F. High Expression of ACE2 on Keratinocytes Reveals Skin as a Potential Target for SARS-CoV-2. J Invest Dermatol. 2020;141(1):206-9.
- 35. Li MY, Li L, Zhang Y, Wang XS. Expression of the

- SARS-CoV-2 cell receptor gene ACE2 in a wide variety of human tissues. Infect Dis Poverty. 2020;9(1):45.
- 36. Joob B, Wiwanitkit V. COVID-19 can present with a rash and be mistaken for dengue. J Am Acad Dermatol. 2020;82(5):e177.
- 37. Fernandez-Nieto D, Ortega-Quijano D, Segurado-Miravalles G, Pindado-Ortega C, Prieto-Barrios M, Jimenez-Cauhe J. Comment on: Cutaneous manifestations in COVID-19: a first perspective. Safety concerns of clinical images and skin biopsies. J Eur Acad Dermatology Venereol. 2020;9(9):4563-9.
- 38. Zhang J jin, Dong X, Cao Y yuan, Yuan Y dong, Yang Y bin, Yan Y qin, et al. Clinical characteristics of 140 patients infected with SARS-CoV-2 in Wuhan, China. Allergy Eur J Allergy Clin Immunol. 2020;75(7):1730-41.
- Estébanez A, Pérez-Santiago L, Silva E, Guillen-Climent S, García-Vázquez A, Ramón MD. Cutaneous manifestations in COVID-19: a new contribution. J Eur Acad Dermatology Venereol. 2020.
- Mazzotta F, Troccili T. Acute Acro-Ischemia in the Child At the Time of Covid-19. Dermatología Pediatr. 2020;30(2):71-4.
- 41. Alramthan A, Aldaraji W. Two cases of COVID-19 presenting with a clinical picture resembling chilblains: first report from the Middle East. Clin Exp Dermatol. 2020;45(6):746-8.
- 42. Gianotti R, Recalcati S, Fantini F, Riva C, Milani M, Dainese E et al. Histopathological Study of a Broad Spectrum of Skin Dermatoses in Patients Affected or Highly Suspected of Infection by COVID-19 in the Northern Part of Italy: Analysis of the Many Faces of the Viral-Induced Skin Diseases in Previous and New Reported Case. Am J Dermatopathol. 2020;42(8):564-70.
- 43. Henry D, Ackerman M, Sancelme E, Finon A, Esteve E. Urticarial eruption in COVID-19 infection. J Eur Acad Dermatology Venereol. 2020;34(6).
- 44. Hunt M, Koziatek C. A Case of COVID-19 Pneumonia in a Young Male with Full Body Rash as a Presenting Symptom. Clin Pract Cases Emerg Med. 2020;4(2):219-21.
- 45. Jimenez-Cauhe J, Ortega-Quijano D, Prieto-Barrios M, Moreno-Arrones OM, Fernandez-Nieto D. Reply to "COVID-19 can present with a rash and be mistaken for dengue": Petechial rash in a patient with COVID-19 infection. J Am Academy Dermatol. 2020;45(6):746-8.
- 46. Kolivras A, Dehavay F, Delplace D, Feoli F, Meiers I, Milone L, et al. Coronavirus (COVID-19) infection–induced chilblains: A case report with histopathologic findings. JAAD Case Reports. 2020;7:573188.
- 47. Mahé A, Birckel E, Krieger S, Merklen C, Bottlaender L. A distinctive skin rash associated with coronavirus disease 2019? J Eur Academy Dermatol Venereol. 2020;36(6).

- 48. Manalo IF, Smith MK, Cheeley J, Jacobs R. A dermatologic manifestation of COVID-19: Transient livedo reticularis. J Am Acad Dermatol. 2020;83(2):700.
- 49. Najarian DJ. Morbilliform exanthem associated with COVID-19. JAAD Case Reports. 2020;6(6):493-4.
- 50. Zhang Y, Cao W, Xiao M, Li YJ, Yang Y, Zhao J et al. Clinical and coagulation characteristics of 7 patients with critical COVID-2019 pneumonia and acro-ischemia. Zhonghua Xue Ye Xue Za Zhi. 2020;41(0):E006.
- 51. Zhang J, Dong X, Cao Y, Yuan Y, Yang Y, Yan Y, et al. Clinical characteristics of 140 patients infected with SARS-CoV-2 in Wuhan, China. Allergy. 2020;75(7):1730-41.
- 52. Casas GC, Català A, Carretero Hernández G,

- Rodríguez-Jiménez P, Fernández-Nieto D, Rodríguez-Villa Lario A, et al. Classification of the cutaneous manifestations of COVI -19: a rapid prospective nationwide consensus study in Spain with 375 cases. Br J Dermatol. 2020;183(1):71-7.
- 53. Fernandez-Nieto D, Jimenez-Cauhe J, Suarez-Valle A, Moreno-Arrones OM, Saceda-Corralo D, Arana-Raja A, et al. Characterization of acute acral skin lesions in nonhospitalized patients: A case series of 132 patients during the COVID-19 outbreak. J Am Acad Dermatol. 2020;83(1):e61-3.

Cite this article as: Firmansyah Y, Tan ST, Elizabeth J, Lauren C. Literature review: manifestation of skin lesion on COVID-19. Int J Res Dermatol 2021;7:327-35.